

C1

C2

C3

BEST AVAILABLE COPY

WRI ST IESION  
BASAL CELL  
APR AGE 85



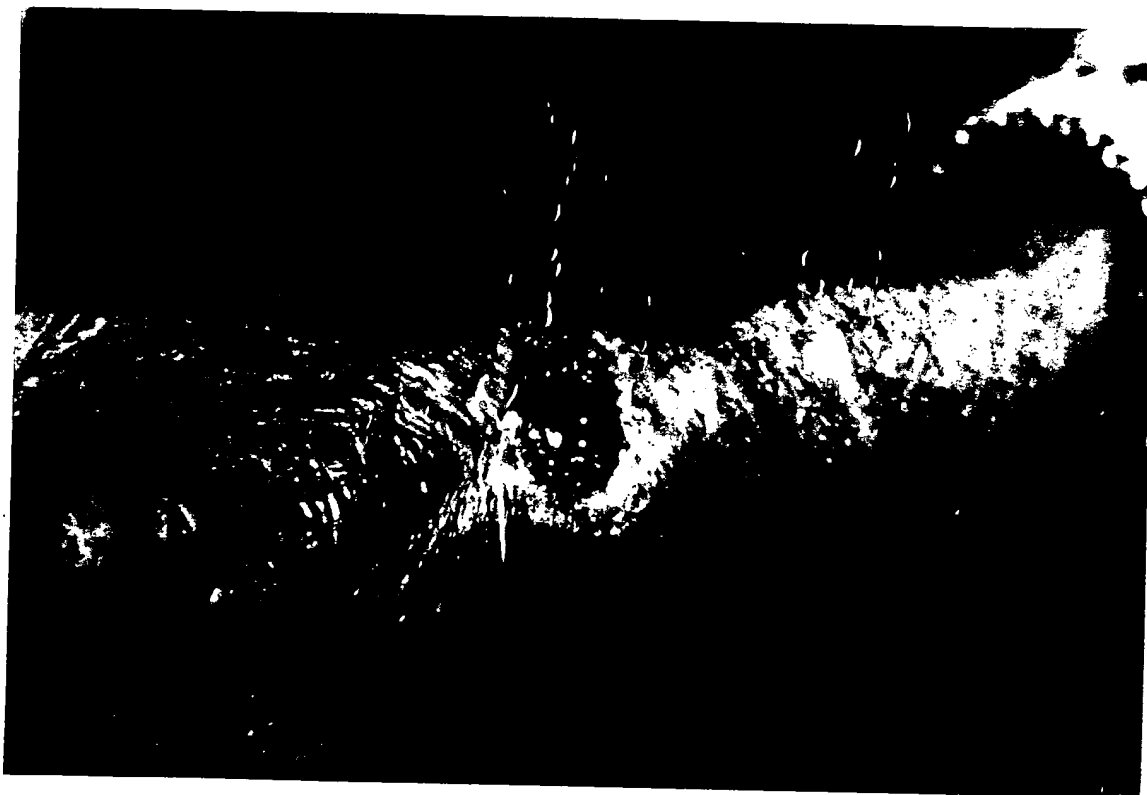

C4



C5

BEST AVAILABLE COPY